

TÜRK NÖROŞİRÜRJİ DERNEĞİ

SÜRELİ YAYINLARI

Turkish Neurosurgery
Yeni Sayısı Yayına Açıldı!



**Turkish
Neurosurgery**
Official Journal of the Turkish Neurosurgical Society

Volume 36 • Number 4 • July 2026



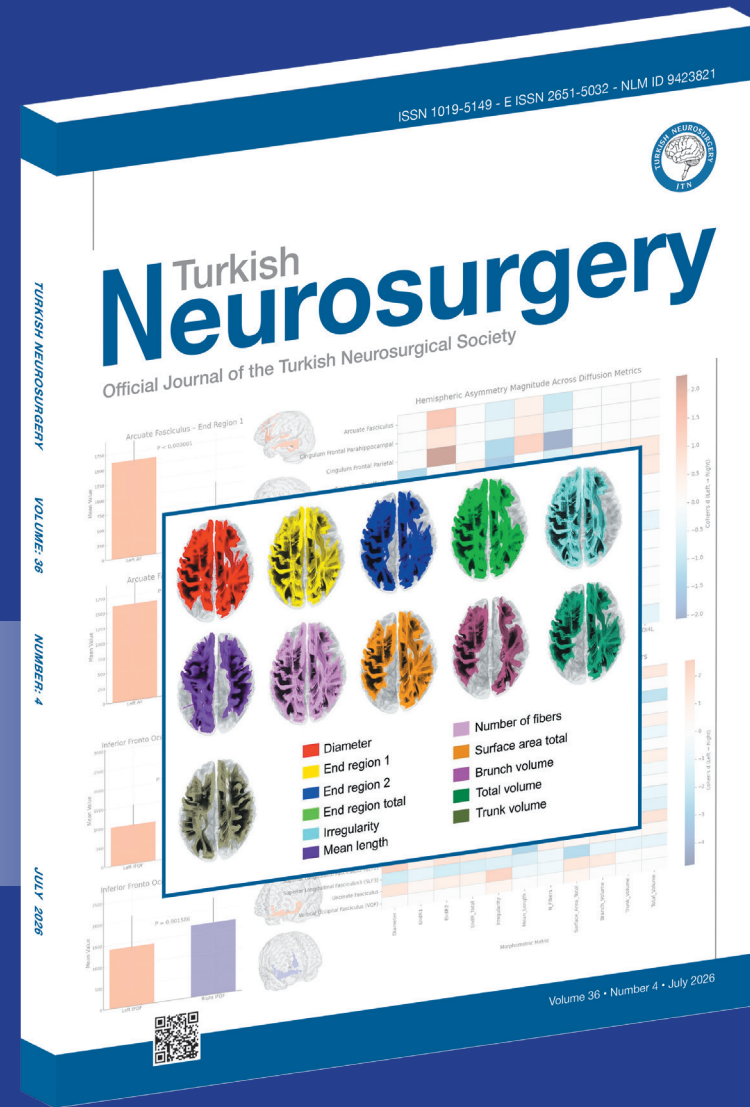

**Turkish
Neurosurgery**
Official Journal of the Turkish Neurosurgical Society

Volume 36 • Number 4 • July 2026

Systematic Review

- Endoscopic-Assisted Chronic Subdural Hematoma Evacuation as an Adjunct to Middle Meningeal Artery Embolization: A Case Series and Systematic Review

Original Investigations

Neuro-Oncology

- Development and External Validation of a Nomogram for Predicting the Survival Outcomes of Patients with Ki-67 Positive Grade 4 Diffuse Gliomas
- Statistical Geometric Morphometric Shape Analysis of Ventricular Shape Changes in Giant Pituitary Adenomas Invading the Third Ventricle
- Minimally Invasive Endoscopic Approach to Large Intraventricular Tumors
- Gamma Knife Radiosurgery for Brain Metastasis from Primary Thyroid Cancer

Spine and Peripheral Nerves

- Posterior Atlantoaxial Fixation in a Single-Center Consecutive Series: Anatomy-Driven C2 Anchorage Selection
- Pro-Con Debate for Thera Tissue Oxygenation in Prone Position during Lumbar Discectomy

Pediatrics

- Effects of Sodium Nitrite on Neural Tube Development in Early-Stage Chick Embryos
- Early and Effective Surgical Treatment of Ossified Cephalohematoma Using a Simple Technique

Neurotrauma

- Nomogram-Based Independent Risk Factor Analysis and Recurrence Prediction for Chronic Subdural Hematoma After Single Burr Hole Drainage
- Determination of Optic Nerve Sheath Diameter Cut-off after Cerebrospinal Fluid Drainage in Adults with Elevated Intracranial Pressure: A Prospective Study

General Neurosurgery and Miscellaneous-Others

- Results of a Long-Term Follow-Up on the Dry-Field Maneuver Application in Hemorrhage Control During Neuroendoscopic Procedures
- Diffusion Tensor Imaging Metrics Reveal Pronounced Hemispheric Asymmetry in Major White Matter Tracts

Case Report

- Recurrent and De Novo Internal Carotid Artery Aneurysms with Severe Stenosis Following Radiation Therapy for Nasopharyngeal Carcinoma: A Rare Case Report
- Advanced Detection of a Small Intracranial Aneurysm Using Photon-Counting Computed Tomography Angiography
- Gamma Knife Radiosurgery-Induced Acute Facial Palsy in Vestibular Schwannoma: A Case Report
- An Unusual Complication After Posterior Thoracolumbar Stabilization Surgery, Renal Hernia: A Case Report

Letter to Editor

- Beyond Mean Arterial Pressure: Critical Nuances in Hemodynamic Targeting for Severe Traumatic Brain Injury